

5018 NE 15TH AVE · PORTLAND, OR 97211 · FAX: (503) 229-8064 · (800) 837-8428 · INFO@VESTIBULAR.ORG · VESTIBULAR.ORG

Enlarged Vestibular Aqueduct Syndrome (EVA)

By Dr. Mohamed Hamid, MD, PhD, EE, with contributions by Dr. Rebekah F. Cunningham, PhD

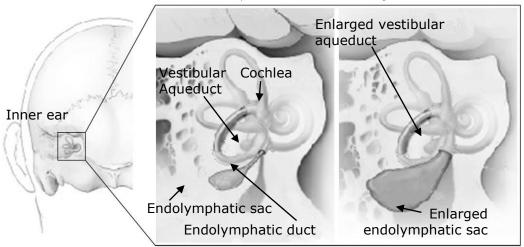

Figure 1: (L) The inner ear as seen from the back of the head, left side. Close-up view of the inner ear comparing a normal (center) and enlarged (right) vestibular aqueduct and endolymphatic sac. Source: National Institute on Deafness and Other Communication Disorders (NIDCD).

The vestibular aqueduct is a tiny, bony canal that extends from the inner ear's endolymphatic space toward the brain. It is shielded by one of the densest bones in the body, the temporal bone, which also houses two sensory organs - the cochlea, which detects sound waves and turns them into nerve signals, which are then sent to the brain, and the vestibular labyrinth, which detects movement and gravity. Inside the vestibular aqueduct is the endolymphatic duct, a tube which carries endolymph to the endolymphatic sac, which is housed on the posterior surface of the temporal bone and contacts the dura mater. The function of the endolymphatic duct and sac is not totally understood, but it is believed that they help maintain the volume and ionic

composition of endolymph necessary for transmitting hearing and balance nerve signals to the brain.

When a vestibular aqueduct is larger than normal (>1.0-1.5 mm), it is known as a large vestibular aqueduct (LVA) or by the term used here, enlarged vestibular aqueduct (EVA). EVA is the most common inner ear malformation associated with sensory hearing loss, and is detected with a CT scan. Hearing loss or balance symptoms associated with an EVA can occur when the endolymphatic duct and sac expand to fill the larger space (see Figure 1). When EVA is associated with such symptoms, it is referred to as EVA syndrome (EVA).

CAUSES

During fetal development, the vestibular aqueduct starts out as a wide tube. By the fifth week it narrows, and by midterm it approaches adult dimension and shape. However, the vestibular aqueduct continues to grow and change until a child is three to four years old. As yet incompletely understood genetic and/or environmental conditions cause EVA. It is clear that EVA is a congenital malformation, however, controversies exist on its origins, with two prevalent theories:

- 1. EVA is caused by arrested development in early gestation, or
- 2. EVA results from aberrant development later in fetal and postnatal life.

It is believed that an EVA does not cause hearing loss, but rather that both are caused by the same underlying defect – i.e. mutations in a gene which causes syndromic and non-syndromic hearing loss.

Hearing loss can be conductive, mixed or sensorineural, and the loss may be stable or fluctuating. Examples of *syndromic* EVA include Pendred syndrome or branchiootorenal syndrome. Syndromic hearing loss associated with EVA can affect other areas of the body. More commonly, the hearing loss associated with EVA is *nonsyndromic*, affecting only ear function.

Just as the cause(s) of EVA remain unclear, much of what is known about it,

e.g. why the hearing loss pattern differs among patients, how many people actually have it, how it causes symptoms, how to effectively treat it, and what the prognosis might be, remains under investigation.

Genetic testing often but not always reveals that EVA is associated with mutation of the SLC26A4 gene (also called the PDS gene) which also causes Pendred syndrome, a condition associated with syndromic hearing loss and thyroid disease. Pendred syndrome occurs in an estimated one-third of people who have EVA² and hearing loss. Hearing loss associated with Pendred syndrome is usually progressive.

EVA can also be associated with branchiootorenal syndrome, which affects the anatomy of the ears, kidney, and neck.

EVA is often associated with other inner ear malformations, such as a Mondini malformation, an incomplete cochlear development that is also linked to a mutation of the PDS gene.

PREVALENCE

The true prevalence of EVA is likely underestimated, as with many inner ear disorders, as it is not always recognized during a medical evaluation. Estimates fall between as high as 5% to 15% in pediatric patients. Some research claims a slight female preponderance. EVA is also associated with vestibular symptoms in some people.

HEARING

It is hearing loss that usually brings EVA to the attention of a physician. Hearing loss can be sensorineural, conductive, or both.

Sensorineural hearing loss (SNHL) is usually related to the cochlea, but sometimes to the vestibulocochlear nerve or the brain's central auditory system. Conductive hearing loss involves a problem conducting sound waves anywhere along the route through the outer ear, tympanic membrane (ear drum) or middle ear (ossicles).

Some people with EVA are born with the hearing loss. However, in most cases of EVA, the hearing loss is sudden and often progressive. It may also appear in adolescence or early adulthood. Generally, this occurs after a minor or major head impact, upper respiratory infection, or air pressure trauma such as occurs during the rapid depressurization of an airplane. The loss is often fluctuant and progressive, but generally the hearing loss occurs in a series of steps. The hearing loss onset or diagnosis is almost always in childhood. In patients with EVA, the hearing loss is usually bilateral (in both ears) but not symmetrical.

VESTIBULAR

Vestibular symptoms are not as common as hearing loss in persons with EVA. Symptoms range from severe episodic vertigo to unsteadiness (usually in adults) to poor coordination and imbalance in children. The symptoms of vestibular

disorders are notoriously difficult for adults to describe; for children, the task is even more challenging. Unless well trained in recognizing vestibular disorders, a physician or audiologist may not ask the questions necessary to identify the patient's vestibular problem.

Physicians and researchers have traditionally devoted more attention and study to the effect of EVA on hearing than on the vestibular system. However, there is an increasing awareness of the impacts of vestibular dysfunction on persons diagnosed with EVA. Vestibular hypofunction is frequent, with other otologic symptoms variable and nonspecific, such as tinnitus and aural fullness. Recently, EVA has been associated with benign paroxysmal positional vertigo (BPPV) as well as endolymphatic hydrops. Recent research has reported that vestibular dysfunction in persons with EVA is *not* uncommon. An increased number of vestibular signs and symptoms are correlated with bilateral EVA. It must also be noted that not all patients with vestibular signs and symptoms have abnormal vestibular test results, and vice versa (a person with EVA may have abnormal vestibular test results but not report symptoms). Physicians and audiologists should be aware of the prevalence of vestibular disorders in patients with EVA.

HOW DOES EVA CAUSE HEARING LOSS AND VESTIBULAR PROBLEMS?

The sensorineural hearing loss and balance symptoms associated with EVA may occur because the enlarged endolymphatic duct and sac are unable to maintain their normal functions. These include maintaining the endolymph volume and ionic composition (concentrations of sodium, potassium, calcium, and chloride) necessary for transmitting hearing and balance nerve signals to the brain. This disrupts inner ear homeostasis, the ionic equilibrium among the compartments of the inner ear that contain either endolymph or perilymph, fluids that have specific and different concentrations of ions.

If related to head trauma, EVA may cause symptoms when the sudden fluctuation in cerebrospinal fluid (CSF) pressure forces highly concentrated proteins into the cochlear duct, which connects the CSF space to the endolymph space inside the cochlea. This is called hyperosmolar reflux.

Conductive hearing loss with EVA may occur due to increased endolymphatic pressure. This pressure reduces the ability of the stapes to move the oval window, which is the membrane separating the middle ear from the fluid-filled inner ear. Because of this dysfunction, sound waves conducted through the middle ear can't be transferred to the cochlea in the inner ear.

CLINICAL EVALUATION

Due to the variable signs of EVA, diagnosis requires special care and attention to a

person's symptoms and medical history, especially for children. In addition to a complete medical history and physical examination, the diagnostic process for uncovering EVA usually involves audiologic and vestibular testing as well as radiologic assessment. Diagnosis is usually done by positively identifying EVA on a CT-scan, or confirming an enlarged endolymphatic duct and sac on high-resolution MRI. Thyroid, renal, and cardiac function may also be analyzed, and genetic screening is sometimes also performed.

TREATMENT

Historically, medical and surgical treatments have not reversed the progression of hearing or vestibular losses from an EVA. Steroid use for sudden hearing loss associated with EVA has not proven effective. Surgical shunting or removal of the endolymphatic sac is harmful and not considered a treatment option.

There is no cure for EVA, but early diagnosis and prevention from (further) head trauma is necessary. People with EVA are cautioned to avoid contact sports and wear a helmet while bicycling or performing other activities that elevate risk of head injury.

Amplification in the form of hearing aids can be helpful. In the case of fluctuating or progressive hearing loss, hearing aids with flexible programming options are necessary. Cochlear implants have also proven to be beneficial in some patients with EVA (this will depend on the

existence of any co-morbid inner ear anomalies). In those persons with related vestibular symptoms, treatment may include vestibular rehabilitation therapy.

Predicting what will ultimately happen in any one case of EVA is difficult because the condition follows no typical course. No relationship exists between how large the aqueduct is and the amount of hearing loss a person may sustain. Some cases progress to profound deafness, some include vestibular losses or difficulties, and other cases lead to neither. It's important to remember that the signs and symptoms of EVA are quite variable.

Hearing difficulties often manifest in early childhood, but there is no reliable way to predict how much hearing loss will occur or how it will (or will not) progress.

Vestibular symptoms may also appear early, but are much more difficult to identify in the very young.

Early diagnosis, treatment and prevention of further progression of EVA's symptoms is essential.

ADDITIONAL RESOURCES

CT images of EVA are available at clevelandhearingbalance.com/media.htm

Some helpful documents available from VEDA at vestibular.org:

- Pediatric Vestibular Disorders: Recognition, Evaluation, and Treatment
- Vestibular Rehabilitation: An Effective,

Evidence-Based Treatment

References

- 1. US National Library of Medicine. "Nonsyndromic deafness." Available at: http://ghr.nlm.nih.gov/condition=nonsyndromicdeafness. Accessed December 14, 2009.
- 2. National Institute on Deafness and Other Communication Disorders (NIDCD). "Enlarged vestibular aqueducts and childhood hearing loss." Available at: www.nidcd.nih.gov/health/hearing/eva.asp. Accessed December 9, 2009.
- 3. Madden C, Halsted M, Benton C, Greinwald J, Choo D. "Enlarged vestibular aqueduct syndrome in the pediatric population." *Otol Neurotol.* 2003;24:625–632.
- 4. Hamid M, Sismanis A. Clinical approach to patients with auditory and vestibular disorders. In: Hamid M, Sismanis A, eds. *Medical Otology and Neurotology: A Clinical Guide to Auditory and Vestibular Disorders*. New York: Thieme; 2006:43–63.
- 5. Turski PA, Seidenwurm DJ, David PC, et al. ACR [American College of Radiology] Appropriateness criteria: vertigo and hearing loss. Available at: www.guideline.gov/summary/summary.aspx?doc_id=9602&nbr=0 05123. Accessed December 16, 2009.
- 6. Dahlen RT, Harnsberger HR, Gray SD, et al. Overlapping thin-section fast spin-echo MR of the large vestibular aqueduct syndrome. *Am J Neuroradiol.* 1997;18:67–75.
- 7. Arjmand EM, Webber A. Audiometric findings in children with a large vestibular aqueduct. *Arch Otolaryngol Head Neck Surg*. 2004;130:1169–1174.
- 8. Miyamoto RT, Bichey BG, Wynne MK, Kirk KI. Cochlear implantation with large vestibular aqueduct syndrome. *Laryngoscope*. 2002;112:1178–1182.
- 9. Oticon: Pediatric Clinical Support: Enlarged Vestibular Aqueduct Syndrome (EVA) http://www.pro.oticonusa.com/~asset/cache.ashx?id=22035&type=14&format=web
 Retrieved from the world wide web 10/18/15. 10. Callison, DM, Horn, KL (1998). Large Vestibular Aqueduct Syndrome: An Overlooked Etiology for Progressive Childhood Hearing Loss. J Am Acad Audiol 9: 285-291 (1998).

11. Arjmand EM, Webber, A. (2004). Audiometric Findings in Children with a Large Vestibular Aqueduct. *Arch Otolaryngol Head Neck Surg.* 130(10):1169-1174.

12. Berrettini, S, Forli, F, Bogazzi, F, Neri, E, Salvatori, L, Casani, AP, Franceschini, SS. (2005). Large vestibular aqueduct syndrome: audiological, radiological, clinical and genetic features. *American Journal of Otolaryngology–Head and Neck Medicine and*

Otolaryngology-Head and Neck Medicine and Surgery 26 (2005) 363-371.

13. NIDCD: Enlarged Vestibular Aqueducts and Childhood Hearing Loss http://www.nidcd.nih.gov/health/hearing/pages/eva.aspx. Retrieved from the world-wide web 10/22/15.

14. Pryor, SP, Madeo, AC, Reynolds, JC, Sarlis, NJ, Arnos, KS, Nance, WE, Yang, Y, Zalewski, CK, Brewer, CC, Butman, JA, Griffith, AJ. (2005). SLC26A4/PDS genotype-phenotype correlation in hearing loss with enlargement of the vestibular aqueduct (EVA): evidence that Pendred syndrome and non-syndromic

EVA are distinct clinical and genetic entities. *J Med Genet 2005;42:159–165*.
15.Zalewski, CK, Chien, WW, King, KA, Muskett, JA, Baron, RE, Butman, JA, Griffith, AJ, Brewer, CC. (2015). Vestibular Dysfunction in Patients with Enlarged Vestibular Aqueduct. *Otolaryngol Head Neck Surg August 2015 vol. 153 no. 2 257262*.
16.Pritchett, C., Zwolan, T., Huq, F., Phillips, A., Parmar, H., Ibrahim, M., Thorne, M. and Telian, S. (2015), Variations in the cochlear implant experience in children with enlarged vestibular aqueduct. *The Laryngoscope*, 125: 2169–2174.

© 2015 Vestibular Disorders Association

VEDA's publications are protected under copyright. For more information, see our permissions guide at vestibular.org.

This document is not intended as a substitute for professional health care.



5018 NE 15TH AVE · PORTLAND, OR 97211 · FAX: (503) 229-8064 · (800) 837-8428 · INFO@VESTIBULAR.ORG · VESTIBULAR.ORG

Did this free publication from VEDA help you?

Thanks to VEDA, vestibular disorders are becoming widely recognized, rapidly diagnosed, and effectively treated.

VEDA's mission is to inform, support, and advocate for the vestibular community.

You can help! Your tax-deductible gift makes sure that VEDA's valuable resources reach the people who can benefit from them most – vestibular patients like you!

IOINI VEDA TO DEFEAT DIZZINIECCIM

	donation of: \$40 \$75 are available; contact us for details.	□ \$100			□ \$2,500
Members receive a Patient Toolkit, a subscription to VEDA's newsletter, <i>On the Level</i> - containing information on diagnosis, treatment, research, and coping strategies - access to VEDA's online member forum, the opportunity to join V-PALS, a pen-pals network for vestibular patients, and more!					
For healthcare professionals: Individual and clinic/hospital memberships are available. Professional members receive a subscription to VEDA's newsletter, a listing in VEDA's provider directory, co-branded educational publications for their patients, access to a multi-specialty online forum, and the opportunity to publish articles on VEDA's website. For details, call (800) 837-8428, email info@vestibular.org or visit https://vestibular.org/membership . MAILING INFORMATION Name					
		City			
	Zip/Postal code				
Telephone	E-mail _				
☐ Send my newsletter by email (Free) ☐ Send my newsletter by mail (U.S. – Free; \$25 outside the U.S.)					
☐ Check or mo	NFORMATION oney order in U.S. funds, payable to	VEDA (encl	osed)		
□ Visa _ □ MC	Card number		Evn. date (mo./yr.)	CSV Code
☐ Amex	cara namber		Exp. date (i		
_	Billing address of card (if different from mailing information)				

Or visit us on our website at https://vestibular.org to make a secure online contribution.